



Radiología



Anatomía

Lectura



Errores

©





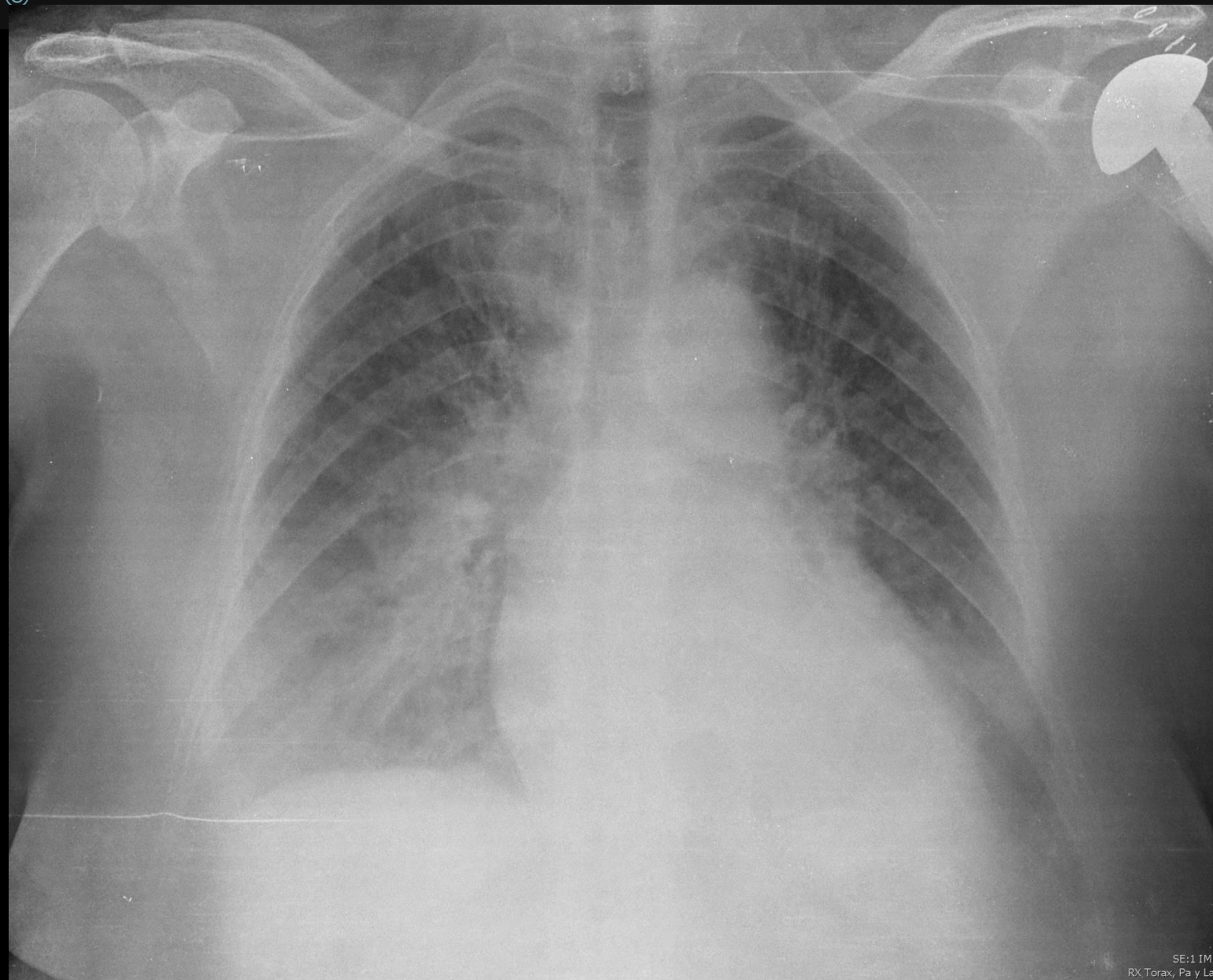

Radiología



Anatomía



Lectura



Errores





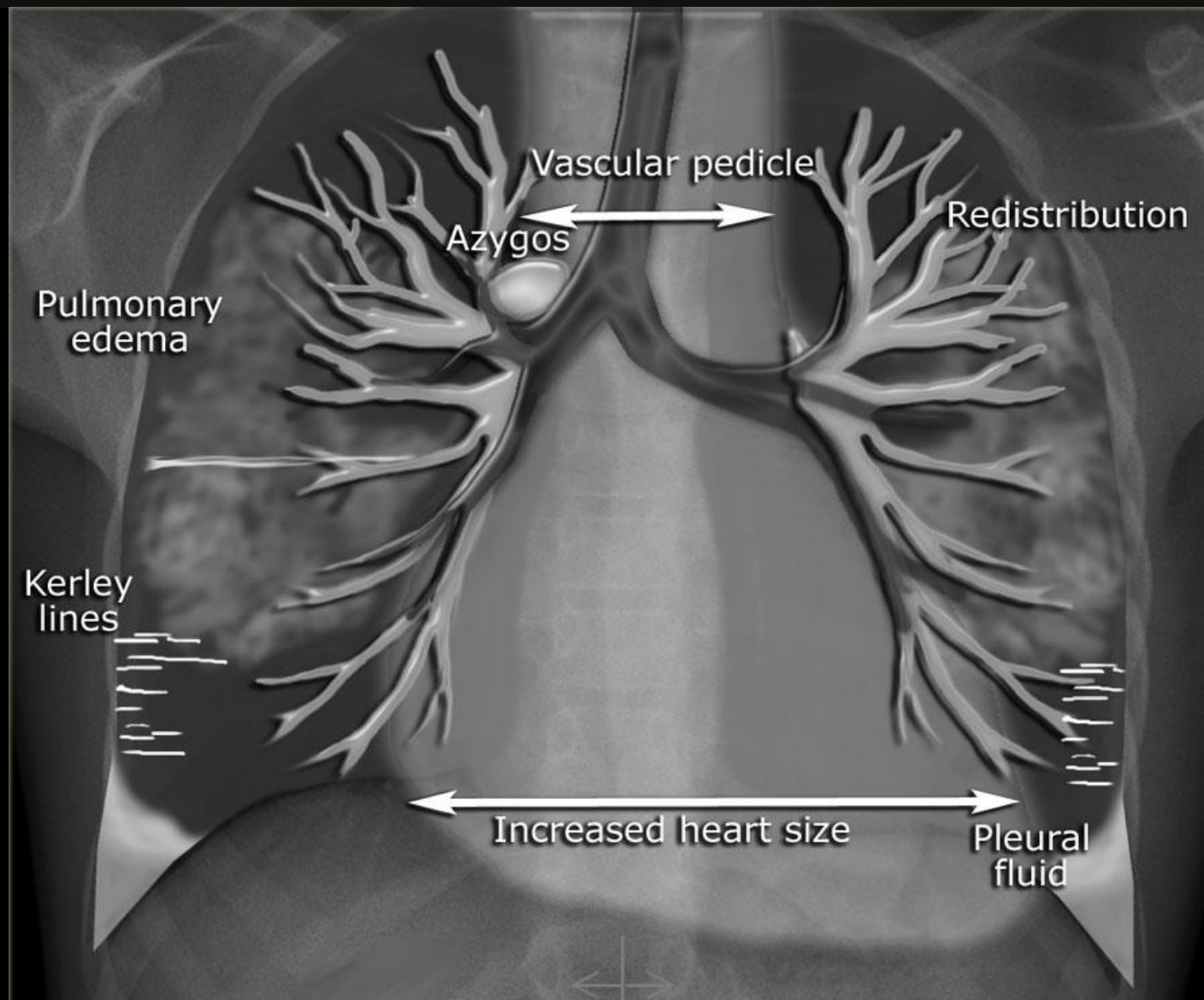

Radiología



Anatomía

Lectura

Errores

NORMAL



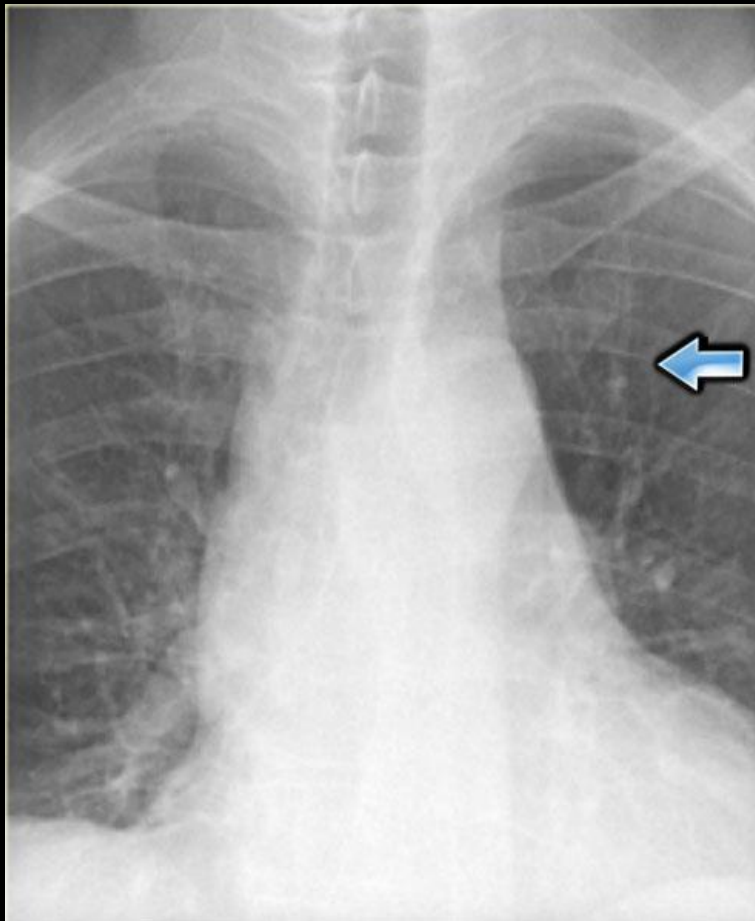

REDISTRIBUCIÓN VASCULAR





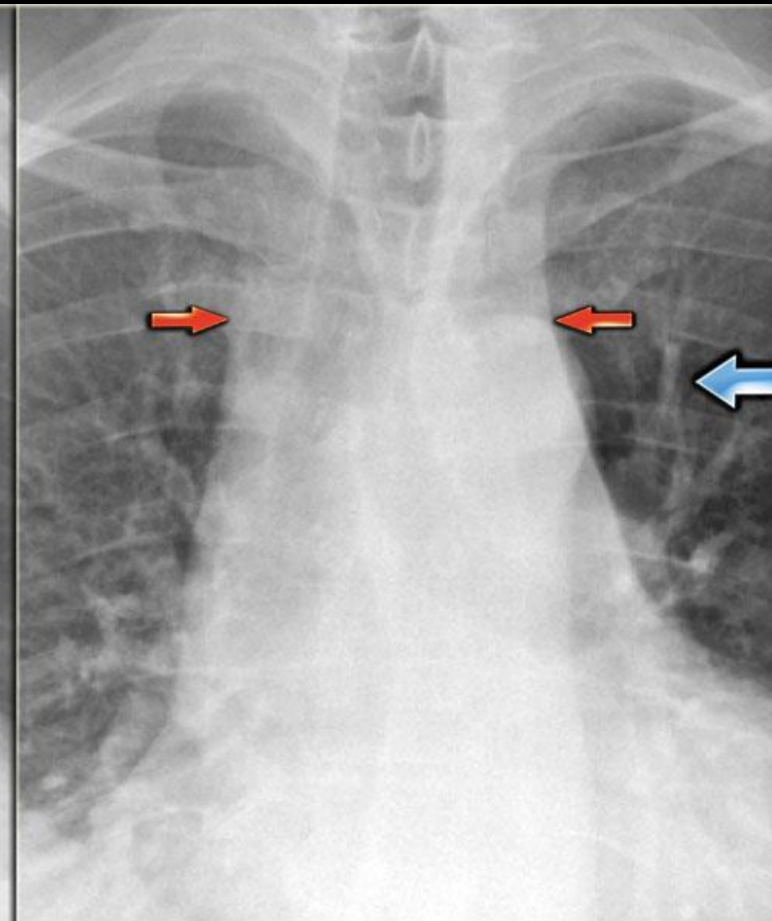

Radiología



Anatomía



Lectura



Errores



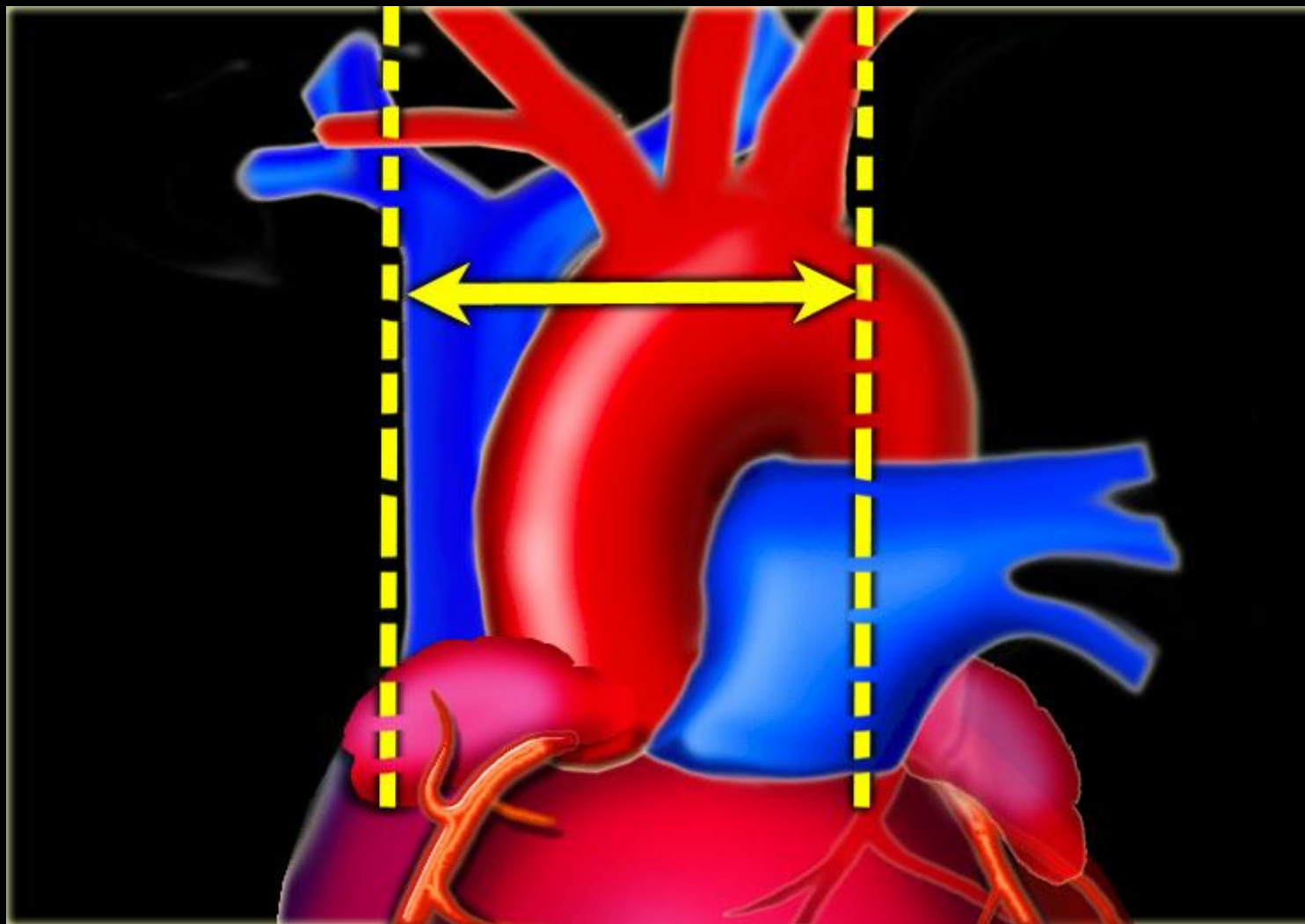

AUMENTO DE LOS VASOS



Radiología



Anatomía



Lectura



Errores



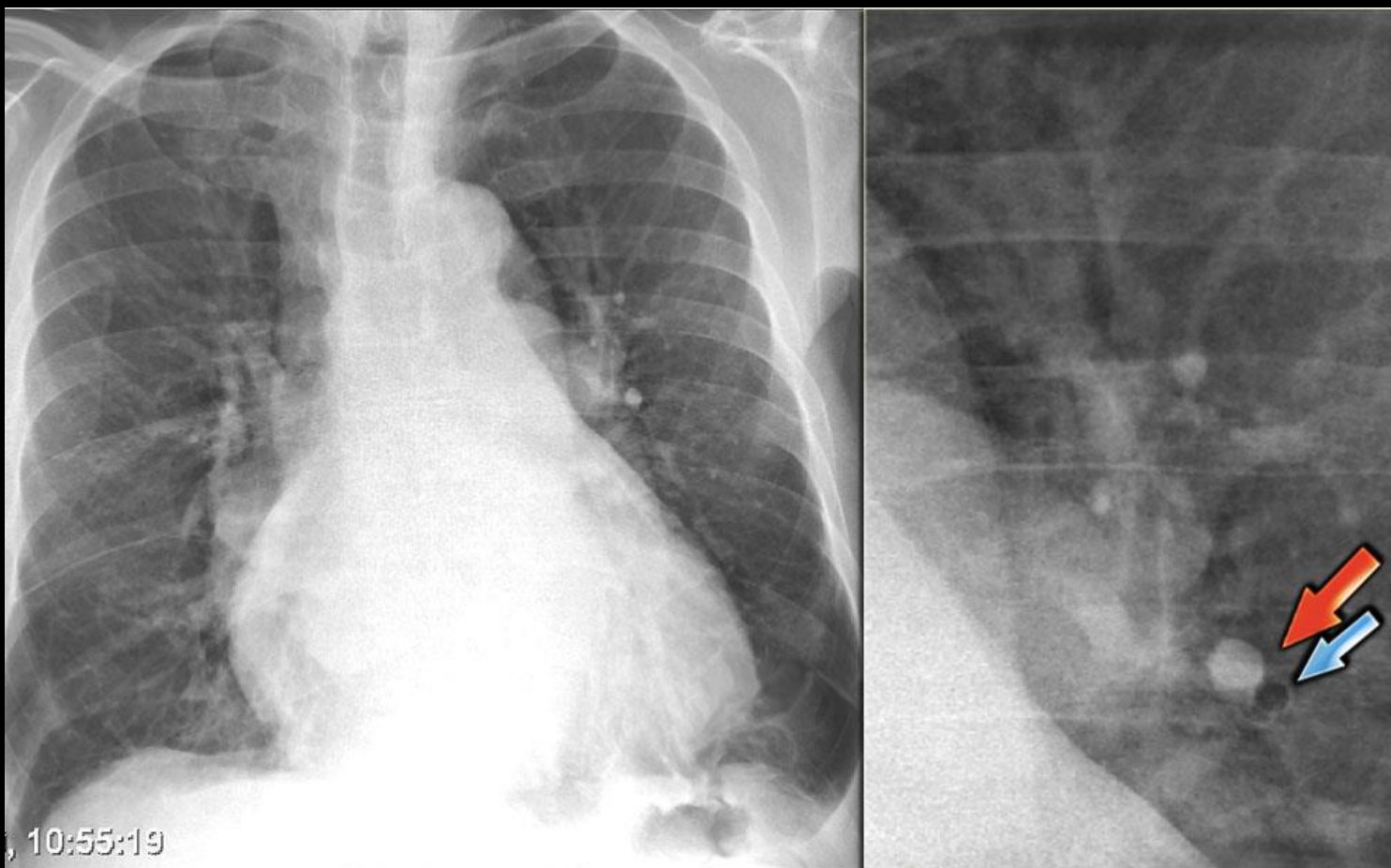

10:55:19



Radiología



Anatomía



Lectura



Errores



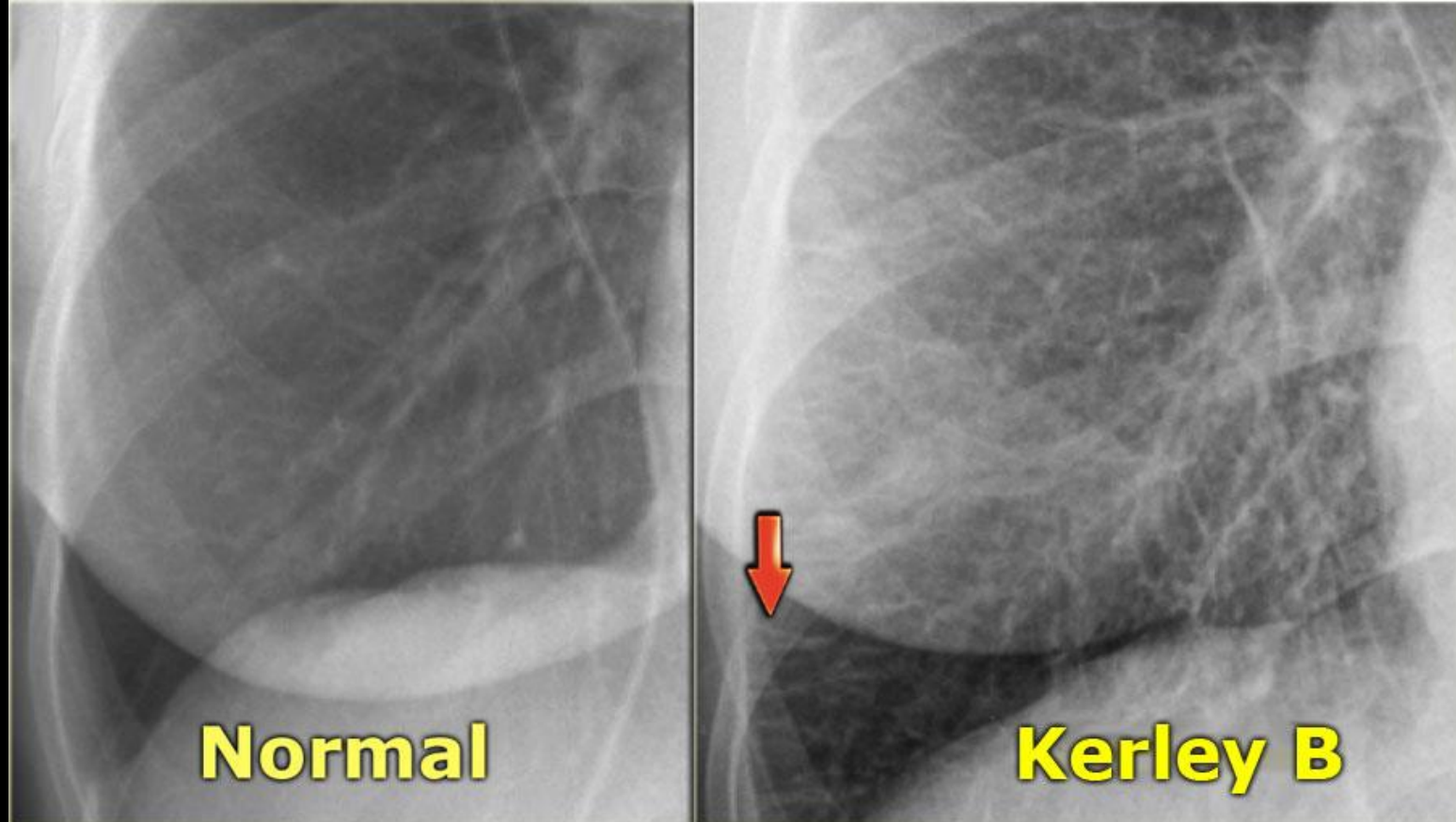

ESTADIO 2



Radiología



Anatomía



Lectura



Errores





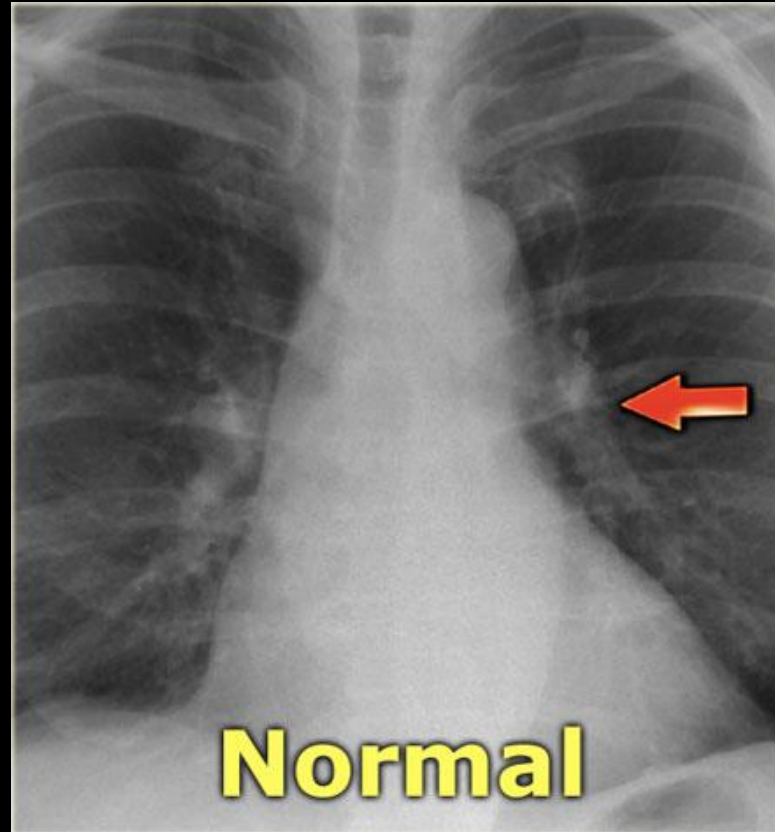

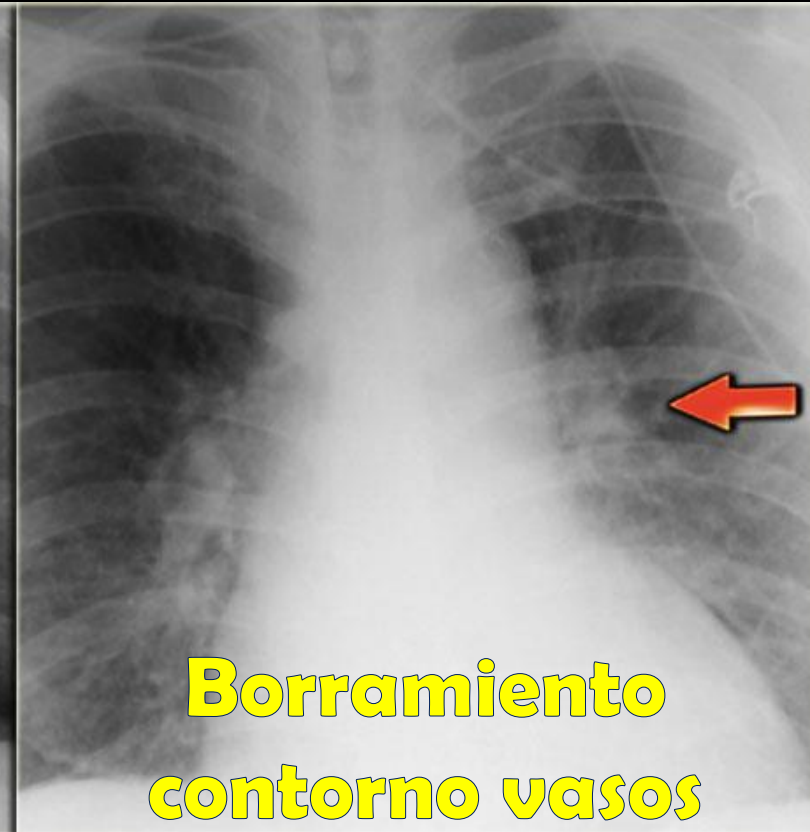

Radiología



Anatomía



Lectura



Errores





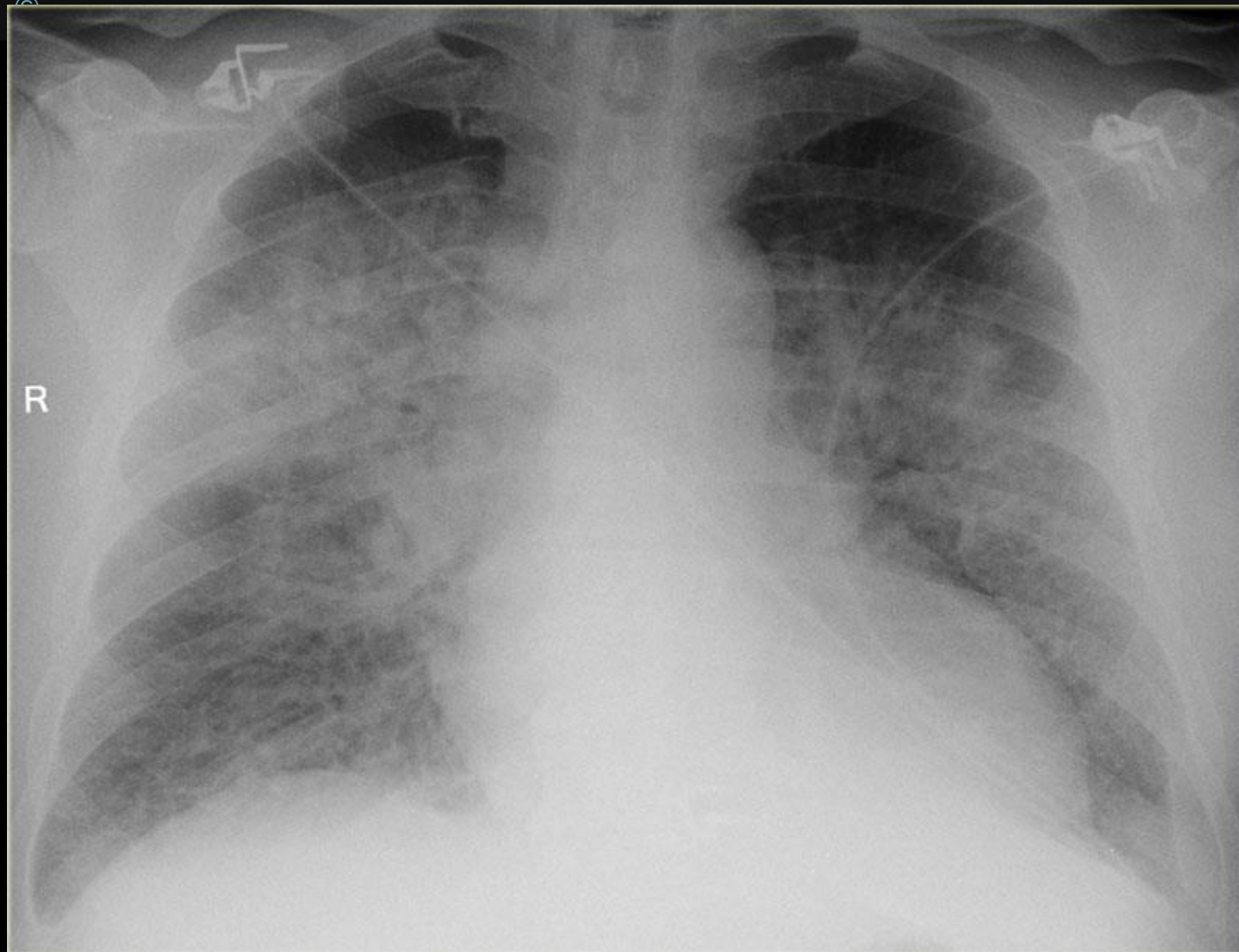

Radiología



Anatomía



Lectura



Errores



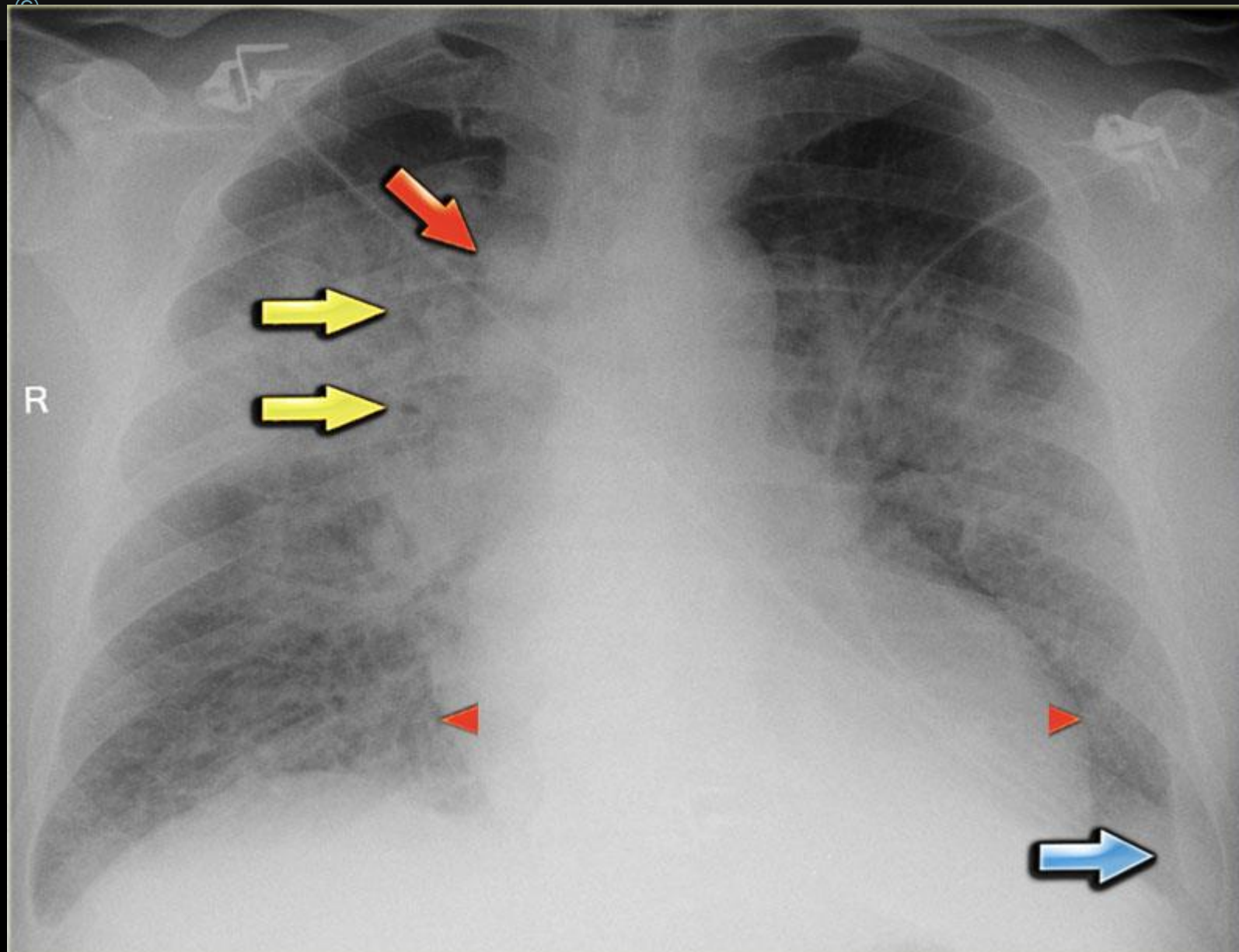

©



Radiología



Anatomía

Lectura



Errores







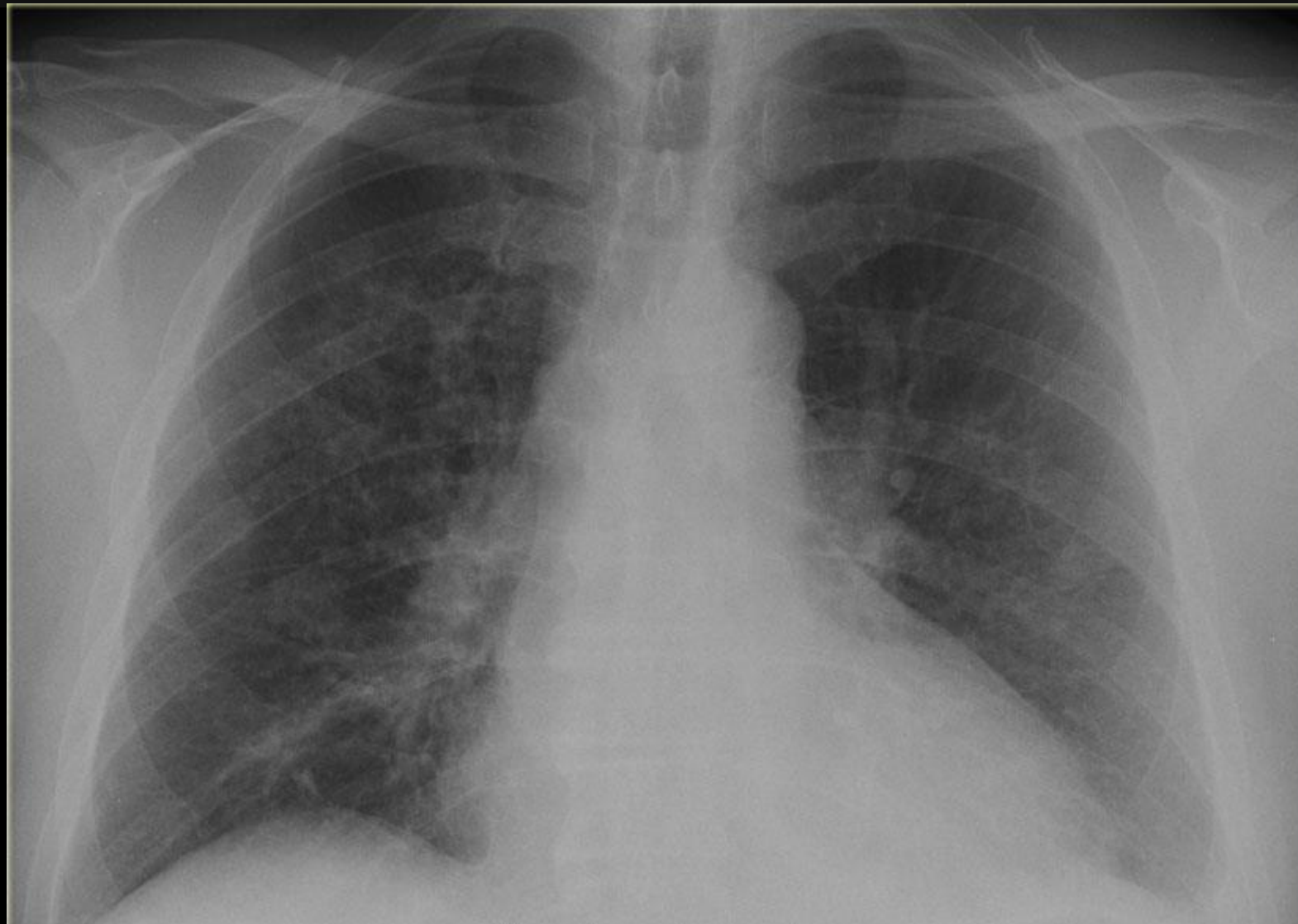

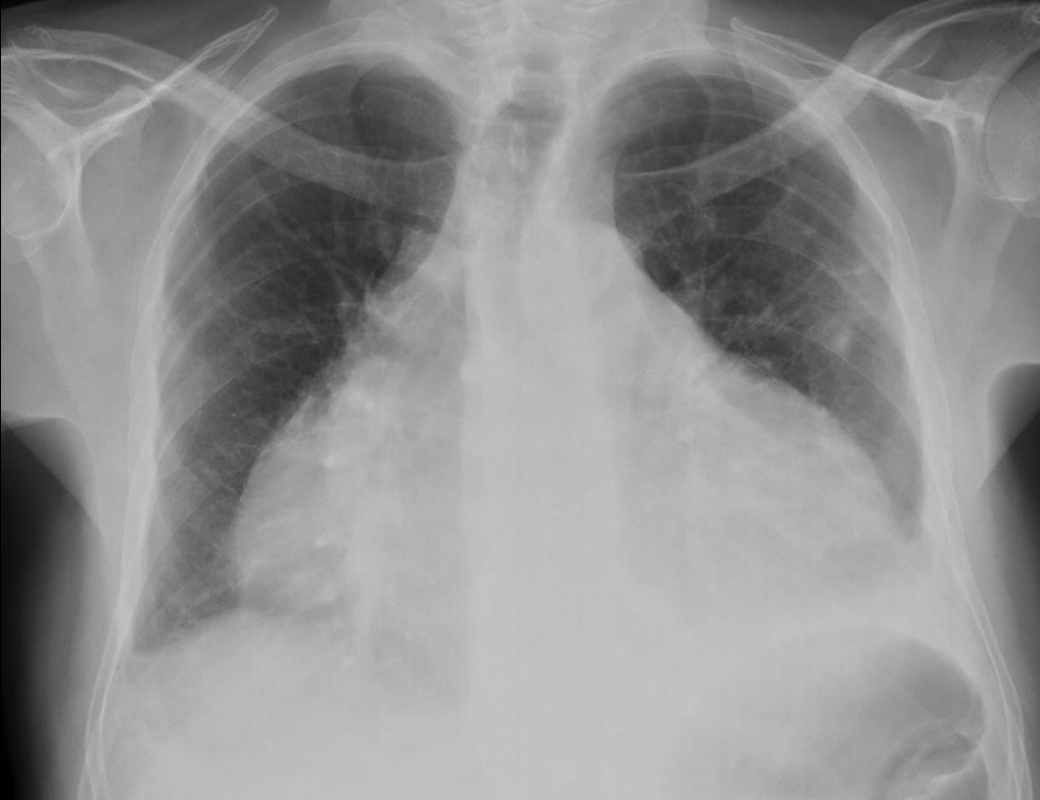

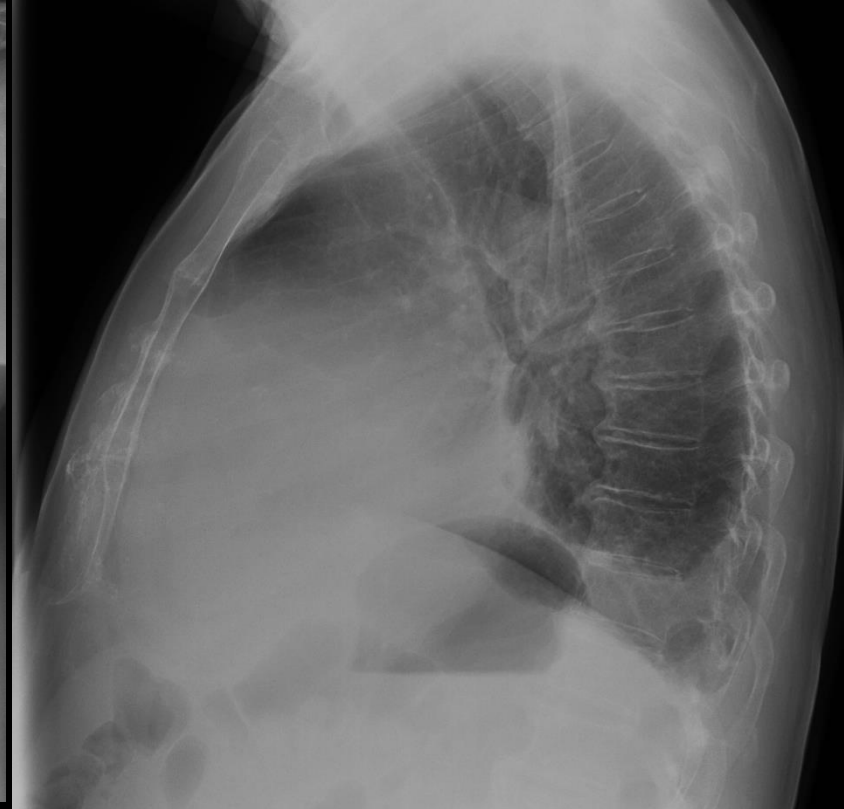

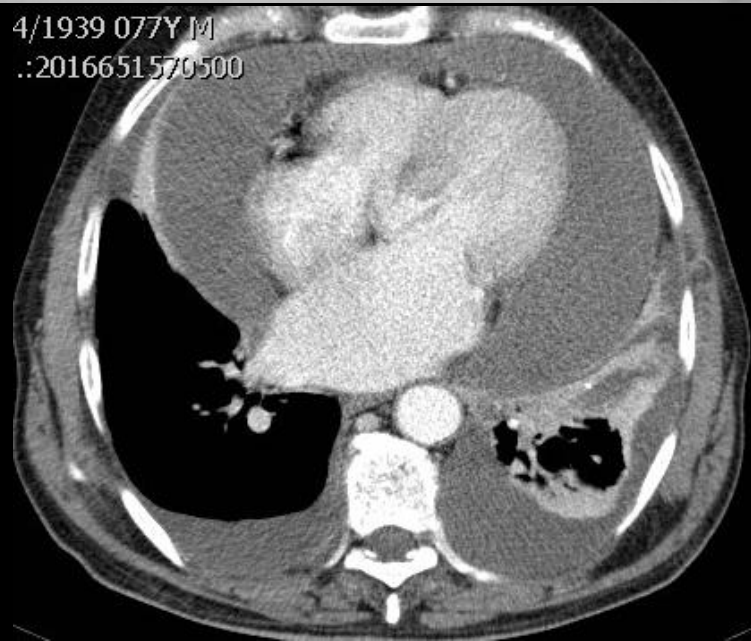

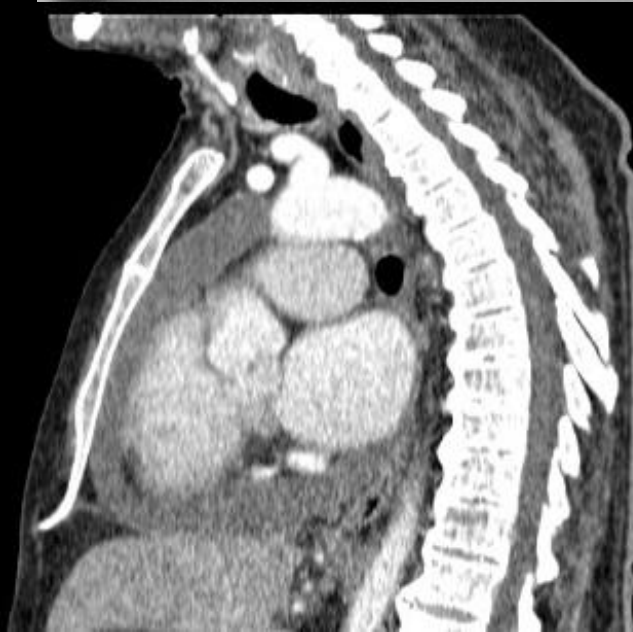

Radiología



Anatomía



Lectura



Errores





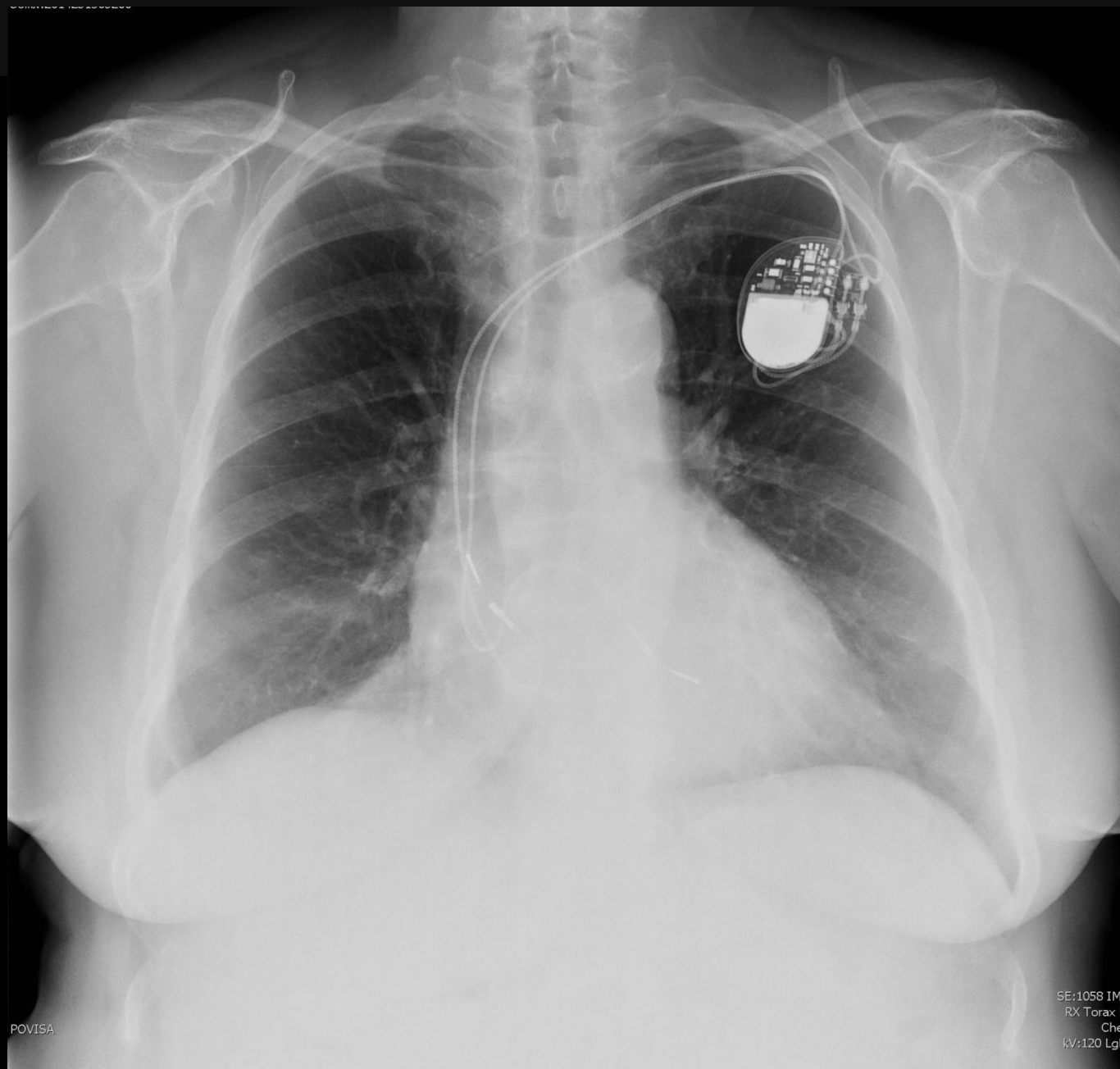

Radiología



Anatomía



Lectura



Errores





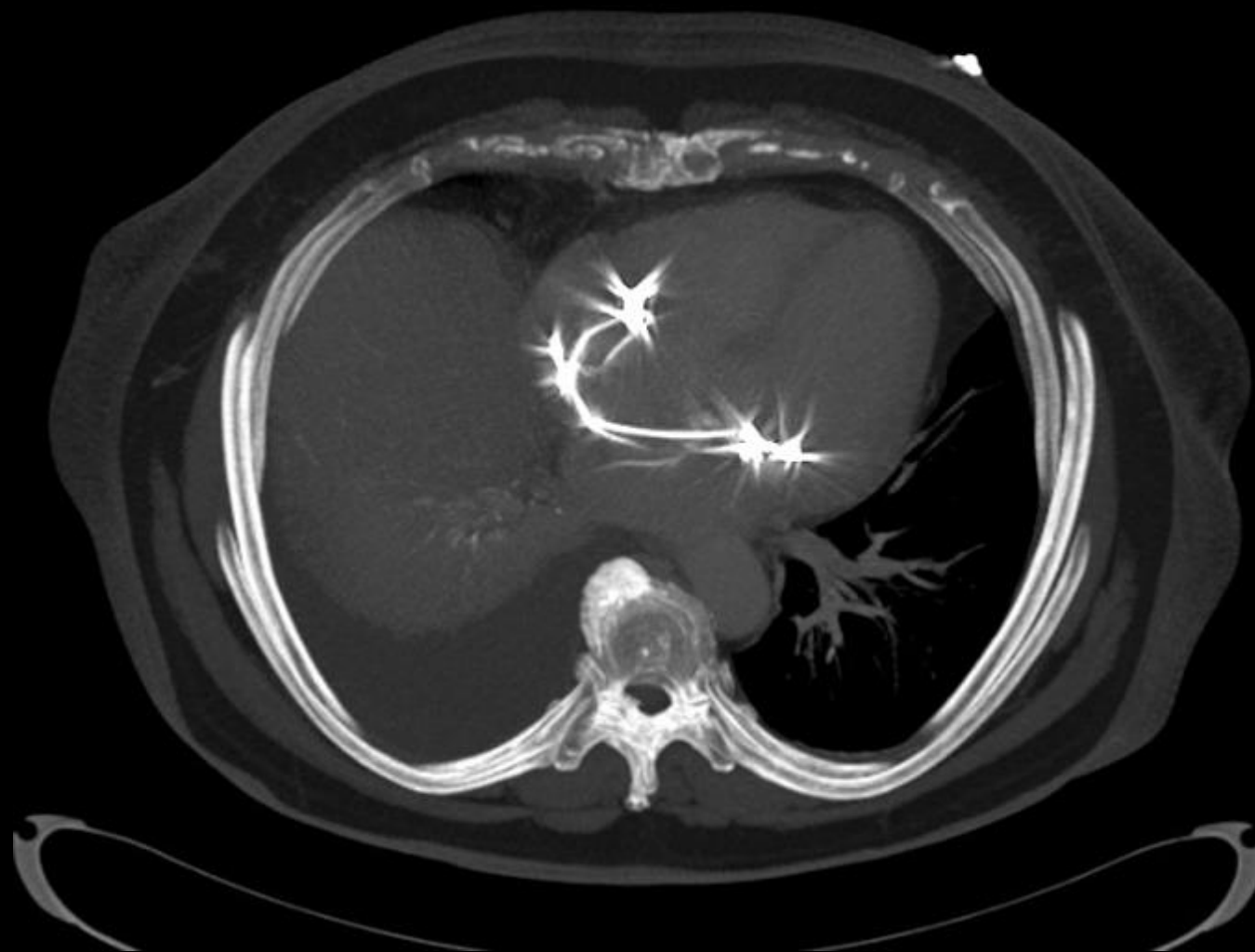

Radiología



Anatomía



Lectura



Errores

CASE 4

These ones were so easy! Try the fourth case that is slightly more tricky!



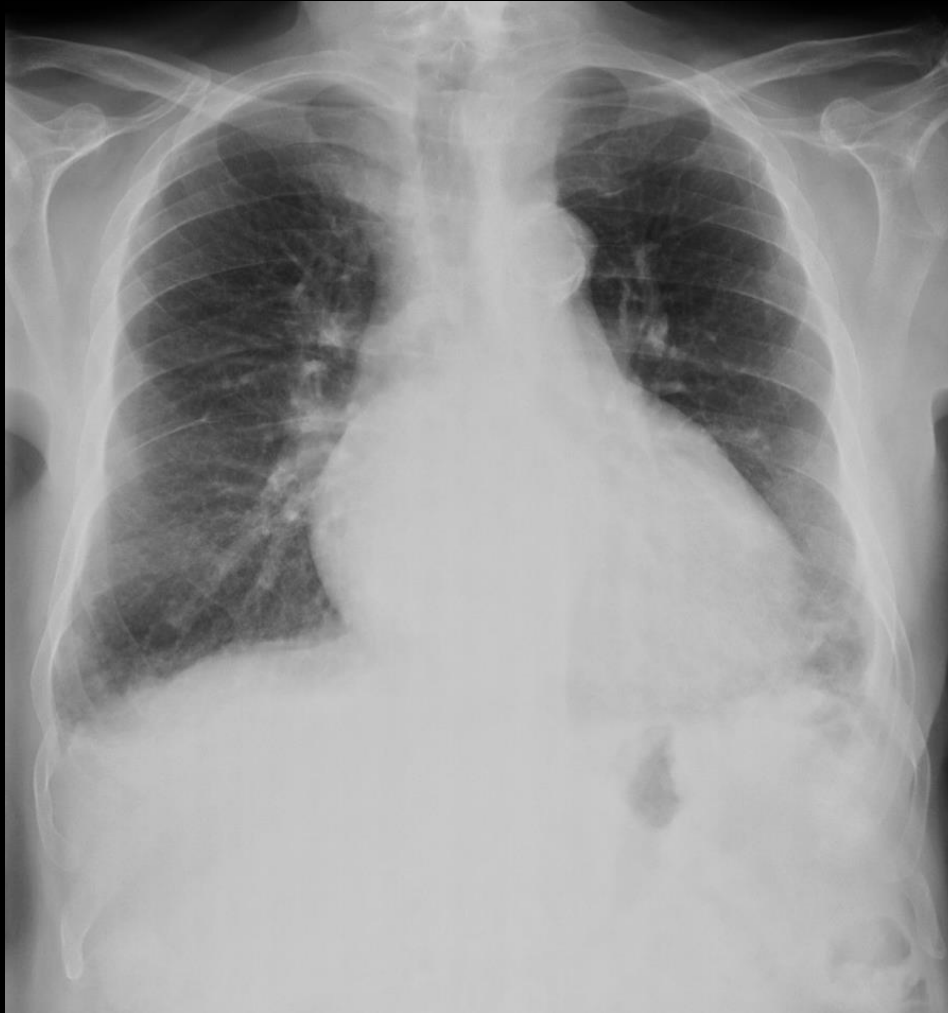

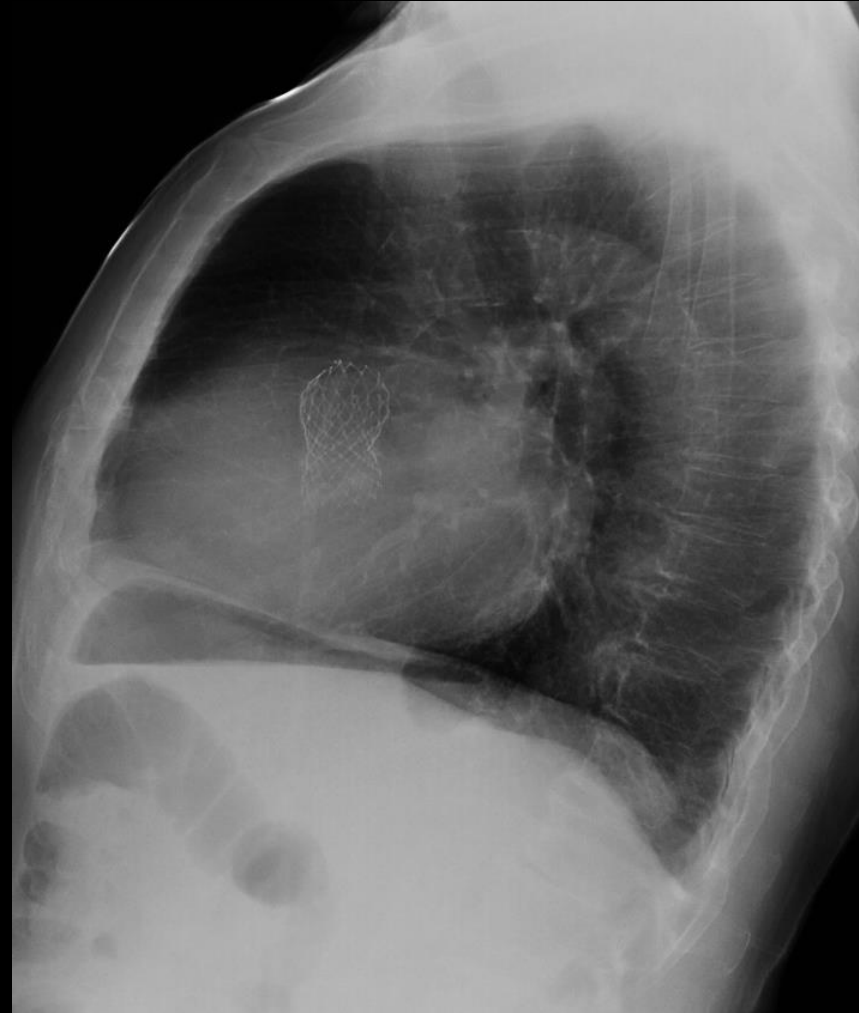

CASE 8

Almost done! Two more cases and you will become a professional in cardiac devices!

